Healing of surgical wounds treated with 810nm, 940nm, and 980nm diode lasers in different operation modes

Emre Aytugar¹, Tugba Unver², Tugce Bicer Aytugar³, Mert Celikten⁴, Firat Selvi⁵, Fatma Canan Alatli⁶, Aslihan Usumez⁷

¹Izmir Katip Celebi University, Faculty of Dentistry, Department of Oral and Dentomaxillofacial Radiology, Izmir, Turkey ²Bezmialem Vakif University, Facult of Dentistry, Department of Oral and Dentomaxillofacial Radiology, Istanbul, Turkey ³Karsiyaka Oral and Dental Health Center, Department of Oral and Maxillofacial Surgery, Izmir, Turkey ⁴Bezmialem Vakif University, Experimental Research and Application Center, Department of Scientific Research Projects, Istanbul, Turkey ⁵Istanbul University, Faculty of Dentistry, Department of Oral and Maxillofacial Surgery, Istanbul, Turkey ⁶Istanbul University, Faculty of Dentistry, Department of Pathology, Istanbul, Turkey ⁷Private Practice, Department of Prosthodontics Istanbul, Turkey

Copyright © 2019 by authors and Annals of Medical Research Publishing Inc.

Abstract

Aim: The aim of the present study was to analyze the comparative effectiveness of the diode lasers having 3 different wave-lengths (810nm, 940nm, 980nm) and also the different application modes on the cellular basis in animal models. Many surgical instruments like scalpel, electrosurgery, and different laser types can be used for surgical incisions. Each of these have their own advantages and disadvantages.

Material and Methods: 10 mm in length and 1 mm in depth dorsal skin incisions were created on 18 male Wistar albino rats via 3 different laser wave-lengths: 810nm (Gigaa, Cheese, China), 940nm(Epic 10, Biolase, USA) and 980nm (SIROlaser Advance, Sirona, Bensheim, Germany). The animals were sacrificed at either post-operative 24 hours, 3 days or 1 week. All incision sites were removed by excisional biopsies and the samples underwent histopathological evaluation.

Results: There were no statistically significant differences in thermal changes, inflammation, and fibrosis in all wave-length groups (p>0.05). The chopped mode of irradiation of all wave-lengths showed significant increase in epithelial closure following the operation (p<0.05). There were significant increases of the granulation tissue formation on the 3rd post-operative day with 940nm using chopped mode and 810nm in continuous mode (p<0.05).

Conclusion: Pulsed mode of lasers accelerates the epithelization regardless of the wave-lengths while 940nm and 810nm lasers in continuous mode speeds up the granulation tissue formation.

Keywords: Diode lasers; wound healing; surgery.

INTRODUCTION

Wound healing is divided into 4 topics as maturation, coagulation, inflammation, and proliferation. The main events occurred during the healing are angiogenesis, epithelization, collagen deposition, and granulation tissue formation in the proliferation phase (1-3).

Numerous surgical instruments have been introduced in dental practice for surgical purpose. These include scalpel, electrosurgery, CO2, Er:YAG, Nd:YAG, and diode lasers. Each of these devices has their own advantages and disadvantages. The steel scalpel, also known as cold knife, has been used extensively for many years because of its minimal damage to the soft tissues (4,5). However, it is quite difficult to provide hemostasis in scalpel surgery due to the bleeding tendency. So operative field cannot be observed clearly especially for cases with hemorrhagic disorders or those on antithrombotic therapy and on highly vascular tissue. Therefore, various advanced technologies have been developed to provide hemostasis. The use of devices that provide both incision and coagulation during the procedure has increased in both medicine and dentistry (6-8).

Electrosurgeryis a surgical process that uses high frequency electrical currents (7). Electrosurgery provides adequate hemostasis by closing the vessels before cutting. On the other hand, wound healing is delayed by extensive thermal damage and also electrosurgery units have the damage of causing muscle fasciculation (5-8).

The use of soft tissue lasers in surgical procedures in dentistry aims to benefit both the dentist and the patient

Received: 09.07.2019 Accepted: 18.07.2019 Available online: 01.08.2019

Corresponding Author. Emre Aytugar, Izmir Katip Celebi University, Faculty of Dentistry, Department of Oral and Dentomaxillofacial Radiology, Izmir, Turkey, **E-mail**: emreaytugar@gmail.com

Ann Med Res 2019;26(8):1647-54

(7,9). Practitioners began to investigate different type of laser for surgical applications. Diode lasers are the most common laser type owing to its compact size affordability and probability to be used in in many procedures such as soft tissue surgery, endodontics, periodontics, orthodontics, bleaching, and low level laser therapy (LLLT). It was introduced in mid-90's by Harris and Pick in 1995. Latest reports have suggested that diode laser with wavelengths between 810 to 970nm in continuous and pulsed mode is a possible equipment for soft tissue procedure in the intraoral region (5,9). Furthermore, diode lasers have a fiber optic tip that provides opportunity to work with or without contact depending on the clinical requirements. Good bleeding control and high hemoglobin absorption are other reasons for this choice. This feature provides clear view of the surgical and bloodless area and also there is often no need for a suture after the incision (4,10,11). The heat generated during laser incision causes carbonization, protein denaturation, drying and evaporation of the application area. As a result of that pain, receptors at the incision area are inhibited. This eliminates the need for anesthesia injection and disinfection of the area. A faster and better healing process provides a good comfort to the patient after the operation so no medication is needed (7, 12).

There are different wave-lengths of diode lasers that were produced by various companies in the market and each diode laser has continuous and pulsative application mode. It has a crucial importance to determine the soft tissue damage resulting from standardized incision using different wave-lengths and application modes (8,13). However, There is no study to assess the efficacy of each diode laser and the efficiency of the mode of application as pulsative or continuous. Therefore, this research aims to investigate the comparative effects of the diode lasers of 3 different wave-lengths (810nm, 940nm, 980nm) and also different application mode on the cellular basis in animal models. The first null hypothesis of the study is that there is no effect of the wave-length and the second one is that there is no effect of mode of application on the wound healing in animal models.

MATERIAL and METHODS

Eighteen male Wistar albino rats (body mass of 250-300 g and 5 months old) were used in the research. Ethical clearance was taken from Committee on Animal Research of Bezmialem Vakif University (Protocol number: 2015/243). Rats were anesthetized by 5 mg/kg xylazine HCL and 35 mg/kg ketamine. Following anesthesia, the dorsum (operative field) of each rat was shaved. After marking the incision line on every rat, 3 different laser wave-lengths; 810nm (Gigaa, Cheese, China), 940nm (Epic 10, Biolase, USA) and 980nm (SIROlaser Advance, Sirona, Bensheim, Germany) were used to create an incision (10 mm in length and 1 mm in depth) on animals' dorsal side to the subcutaneous level using the lasers in continuous (3 W/cm²) or chopped modes (3 W/cm² 50% Duty cycle). Totally each rat had 6 incisions that were cut at least 1 cm apart.

Rats were sacrificed after 24 hours, 3 days or 1 week. Incision areas of the dorsal side of each rat were removed from region by excision and the specimens underwent histopathological evaluation. Samples were fixed with formalin (10%) and processed normally. These were disintegrated and with hematoxylin-eosin. Light microscope (CX 31; Olympus, Tokyo, Japan.) was used for histopathological evaluation. Sections were evaluated by a pathologist and thermal changes, closure of epithelium granulation tissue, inflammation, and fibrosis were recorded (grading range 0 to 3+).

Statistical analysis

Statistical analysis was performed with Statistical Package for Social Science (SPSS v.22. Chicago.IL, USA) for Windows 10.0 and where appropriate Kruskal Wallis and Mann Whitney U tests were performed for paired comparisons between groups (Statistically significant at the level p<0.05).

RESULTS

There were no statistically significant difference in the thermal changes, epithelial closure grade, levels of granulation tissue, inflammation levels, and fibrosis among first day, third day, and seventh days of wave-lengths when pulsed and continuous mode were used (Table 1). For all wave-lengths; there were no statistically significant differences between the pulsed and continuous modes in terms of thermal change levels, epithelial closure grades, granulation tissue levels, inflammation levels, and fibrosis levels on the first day, third day, and seventh days (Table 2).

Figure 1 shows the thermal changes on the tissues after laser irradiations groups. There were gradually decrease day by day in all wave-lengths and application modes; however, there were no statistically differences among the tested days (p>0.05).

There were statistically significant difference between the epithelial closure grades on the first day, third day and seventh day when used in pulsed mode and using 810nm laser (p=0.031) or 940nm laser (p=0.015) or 980nm laser (p=0.008) (Table 3). After bilateral comparisons to determine the days of significance; the level of epithelial closure in the seventh day was found significantly higher on the first day in all wave-length groups (p<0.05). There was no significant difference between epithelial closure grades on the first day and on the third day in all wave-length groups (p>0.05) (Figure 2).

When 810nm laser and the 940nm lasers were used in pulsed mode, there were statistically significant differences among granulation tissue levels on the first day, third day and seventh day (p<0.05) (Table 3). After bilateral comparisons to determine the days of significance; the level of granulation tissue texture on the seventh day

Ann Med Res 2019;26(8):1647-54

was significantly higher on the first day (p<0.05) and on the third day (p<0.05). There was no significant difference between granulation tissue levels on the first and third days (p>0.05) (Figure 3).

When running in continuous mode and using 810nm, 940nm and the 980nm diode laser, there were statistically significant differences among the granulation tissue levels on the first day, third day and seventh day (p<0.05) (Table 3). Level of granulation texture on the first day was found significantly lower on the third and seventh days (p<0.05). Granulation tissue texture on the third day was significantly lower on the seventh day (p<0.05) in 810nm laser group, however was not statistically different in 940nm and 980nm laser groups (p>0.05) (Table 3).

Mode	Day	Wave-lengths	Thermal change	Epithelial closure grade	Granulation tissue	Inflammation	Fibrosis
			Mean±SD (median)	Mean±SD (median)	Mean±SD (median)	Mean±SD (median)	Mean±SD (median)
Pulsative	1st day	810nm	2.83±0.41 (3)	0±0 (0)	1±1.1 (1)	2.33±0.52 (2)	0±0 (0)
		940nm	2.83±0.41 (3)	0±0 (0)	0.67±0.82 (0.5)	2±0.89 (2)	0±0 (0)
		980nm	2.83±0.41 (3)	0±0 (0)	1±1.1 (1)	1.5±0.84 (1)	0±0 (0)
		р	1.000	1.000	0.836	0.181	1.000
	3rd day	810nm	2.33±0.82 (2.5)	0.17±0.41 (0)	1.67±0.82 (1.5)	2.33±0.82 (2.5)	0.17±0.41 (0
		940nm	2.67±0.52 (3)	0.33±0.52 (0)	2±0.89 (2)	2±0.63 (2)	0.17±0.41 (0
		980nm	2.67±0.52 (3)	0±0 (0)	2±0.89 (2)	1.5±0.55 (1.5)	0.33±0.52 (
		р	0.683	0.322	0.728	0.139	0.738
	7th day	810nm	1.67±1.03 (2)	1±1.1 (1)	3±0 (3)	2±0.89 (2)	0.5±0.55 (0.
		940nm	2.17±0.98 (2.5)	0.83±0.41 (1)	2.67±0.82 (3)	1.67±0.82 (1.5)	0.67±0.82 (0
		980nm	2.33±0.82 (2.5)	0.67±0.52 (1)	2.5±0.55 (2.5)	2±0.63 (2)	0.67±0.82 (0
		р	0.474	0.845	0.161	0.663	0.953
Continuous	1st day	810nm	2.33±0.82 (2.5)	0±0 (0)	0.67±0.82 (0.5)	1.83±0.98 (1.5)	0.17±0.41 (
		940nm	2.83±0.41 (3)	0±0 (0)	0.83±0.98 (0.5)	1.67±0.82 (1.5)	0.33±0.82 (
		980nm	2.83±0.41 (3)	0±0 (0)	0.83±0.98 (0.5)	1.83±0.98 (1.5)	0±0 (0)
		р	0.299	1.000	0.954	0.954	0.586
	3rd day	810nm	2.67±0.52 (3)	0.17±0.41 (0)	2.17±0.75 (2)	2.67±0.52 (3)	0.33±0.52 (
		940nm	2.17±0.75 (2)	0.5±0.55 (0.5)	2.33±0.52 (2)	2.17±0.41 (2)	0.33±0.52 (
		980nm	2.67±0.52 (3)	0.17±0.41 (0)	2.17±0.98 (2.5)	2.33±1.03 (3)	0.5±0.55 (0
		р	0.328	0.351	0.948	0.349	0.802
	7th day	810nm	1.83±0.98 (1.5)	0.5±0.55 (0.5)	3±0 (3)	2.33±0.82 (2.5)	0.5±0.55 (0.
		940nm	2.33±1.03 (3)	0.67±0.52 (1)	2.5±0.84 (3)	2.33±0.82 (2.5)	0.67±0.52 (
		980nm	2.67±0.82 (3)	0.5±0.55 (0.5)	2.67±0.52 (3)	2.17±0.98 (2.5)	0.33±0.52 (
		р	0.283	0.809	0.298	0.954	0.533

n=6 pergroup nm: nanometer

SD: Standard Deviation

Wave-length	Day	Mode	Thermal change	Epithelial closure grade	Granulation tissue	Inflammation	Fibrosis
			Mean±SD (median)	Mean±SD (median)	Mean±SD (median)	Mean±SD (median)	Mean±SD (median)
310nm	1st day	Pulsative	2.83±0.41 (3)	0±0 (0)	1±1.1 (1)	2.33±0.52 (2)	0±0 (0)
		Continuous	2.33±0.82 (2.5)	0±0 (0)	0.67±0.82 (0.5)	1.83±0.98 (1.5)	0.17±0.41 (0
		р	0.211	1.000	0.600	0.306	0.317
	3rd day	Pulsative	2.33±0.82 (2.5)	0.17±0.41 (0)	1.67±0.82 (1.5)	2.33±0.82 (2.5)	0.17±0.41 (0
		Continuous	2.67±0.52 (3)	0.17±0.41 (0)	2.17±0.75 (2)	2.67±0.52 (3)	0.33±0.52 (0
		р	0.465	1.000	0.268	0.465	0.523
	7th day	Pulsative	1.67±1.03 (2)	1±1.1 (1)	3±0 (3)	2±0.89 (2)	0.5±0.55 (0.
		Continuous	1.83±0.98 (1.5)	0.5±0.55 (0.5)	3±0 (3)	2.33±0.82 (2.5)	0.5±0.55 (0.
		р	0.867	0.423	1.000	0.495	1.000
40nm	1st day	Pulsative	2.83±0.41 (3)	0±0 (0)	0.67±0.82 (0.5)	2±0.89 (2)	0±0 (0)
		Continuous	2.83±0.41 (3)	0±0 (0)	0.83±0.98 (0.5)	1.67±0.82 (1.5)	0.33±0.82 (
		р	1.000	1.000	0.794	0.495	0.317
	3rd day	Pulsative	2.67±0.52 (3)	0.33±0.52 (0)	2±0.89 (2)	2±0.63 (2)	0.17±0.41 (
		Continuous	2.17±0.75 (2)	0.5±0.55 (0.5)	2.33±0.52 (2)	2.17±0.41 (2)	0.33±0.52 (
		р	0.212	0.575	0.484	0.598	0.523
	7th day	Pulsative	2.17±0.98 (2.5)	0.83±0.41 (1)	2.67±0.82 (3)	1.67±0.82 (1.5)	0.67±0.82 (0
		Continuous	2.33±1.03 (3)	0.67±0.52 (1)	2.5±0.84 (3)	2.33±0.82 (2.5)	0.67±0.52 (
		р	0.715	0.523	0.598	0.176	0.859
80nm	1st day	Pulsative	2.83±0.41 (3)	0±0 (0)	1±1.1 (1)	1.5±0.84 (1)	0±0 (0)
		Continuous	2.83±0.41 (3)	0±0 (0)	0.83±0.98 (0.5)	1.83±0.98 (1.5)	0±0 (0)
		р	1.000	1.000	0.799	0.527	1.000
	3rd day	Pulsative	2.67±0.52 (3)	0±0 (0)	2±0.89 (2)	1.5±0.55 (1.5)	0.33±0.52 (0
		Continuous	2.67±0.52 (3)	0.17±0.41 (0)	2.17±0.98 (2.5)	2.33±1.03 (3)	0.5±0.55 (0.
		р	1.000	0.317	0.733	0.125	0.575
	7th day	Pulsative	2.33±0.82 (2.5)	0.67±0.52 (1)	2.5±0.55 (2.5)	2±0.63 (2)	0.67±0.82 (0
		Continuous	2.67±0.82 (3)	0.5±0.55 (0.5)	2.67±0.52 (3)	2.17±0.98 (2.5)	0.33±0.52 (
		р	0.338	0.575	0.575	0.670	0.465

SD: Standard Deviation

Mode	Day	Wave-lengths	Thermal change	Epithelial closure grade	Granulation tissue	Inflammation	Fibrosis
			Mean±SD (median)	Mean±SD (median)	Mean±SD (median)	Mean±SD (median)	Mean±SD (median)
	810nm	1st day	2.83±0.41 (3)	0±0 (0)	1±1.1 (1)	2.33±0.52 (2)	0±0 (0)
		3rd day	2.33±0.82 (2.5)	0.17±0.41 (0)	1.67±0.82 (1.5)	2.33±0.82 (2.5)	0.17±0.41 (0
		7th day	1.67±1.03 (2)	1±1.1 (1)	3±0 (3)	2±0.89 (2)	0.5±0.55 (0.5
		р	0.066	0.031 [.]	0.004*	0.714	0.119
	940nm	1st day	2.83±0.41 (3)	0±0 (0)	0.67±0.82 (0.5)	2±0.89 (2)	0±0 (0)
Pulsative		3rd day	2.67±0.52 (3)	0.33±0.52 (0)	2±0.89 (2)	2±0.63 (2)	0.17±0.41 (0
		7th day	2.17±0.98 (2.5)	0.83±0.41 (1)	2.67±0.82 (3)	1.67±0.82 (1.5)	0.67±0.82 (0.
		р	0.351	0.015 [.]	0.010*	0.663	0.110
	980nm	1st day	2.83±0.41 (3)	0±0 (0)	1±1.1 (1)	1.5±0.84 (1)	0±0 (0)
		3rd day	2.67±0.52 (3)	0±0 (0)	2±0.89 (2)	1.5±0.55 (1.5)	0.33±0.52 (0
		7th day	2.33±0.82 (2.5)	0.67±0.52 (1)	2.5±0.55 (2.5)	2±0.63 (2)	0.67±0.82 (0.
		р	0.423	0.008*	0.049*	0.298	0.150
Continuous	810nm	1st day	2.33±0.82 (2.5)	0±0 (0)	0.67±0.82 (0.5)	1.83±0.98 (1.5)	0.17±0.41 (0
		3rd day	2.67±0.52 (3)	0.17±0.41 (0)	2.17±0.75 (2)	2.67±0.52 (3)	0.33±0.52 (0
		7th day	1.83±0.98 (1.5)	0.5±0.55 (0.5)	3±0 (3)	2.33±0.82 (2.5)	0.5±0.55 (0.
		р	0.267	0.119	0.002*	0.267	0.492
	940nm	1st day	2.83±0.41 (3)	0±0 (0)	0.83±0.98 (0.5)	1.67±0.82 (1.5)	0.33±0.82 (0
		3rd day	2.17±0.75 (2)	0.5±0.55 (0.5)	2.33±0.52 (2)	2.17±0.41 (2)	0.33±0.52 (0
		7th day	2.33±1.03 (3)	0.67±0.52 (1)	2.5±0.84 (3)	2.33±0.82 (2.5)	0.67±0.52 (1
		р	0.270	0.057	0.017*	0.261	0.348
	980nm	1st day	2.83±0.41 (3)	0±0 (0)	0.83±0.98 (0.5)	1.83±0.98 (1.5)	0±0 (0)
		3rd day	2.67±0.52 (3)	0.17±0.41 (0)	2.17±0.98 (2.5)	2.33±1.03 (3)	0.5±0.55 (0.
		7th day	2.67±0.82 (3)	0.5±0.55 (0.5)	2.67±0.52 (3)	2.17±0.98 (2.5)	0.33±0.52 (0
		р	0.803	0.119	0.017*	0.643	0.160

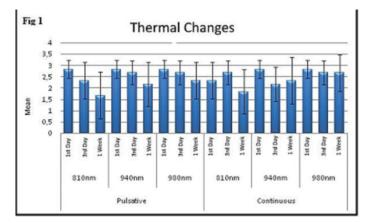

Figure 1. The mean degrees of thermal changes

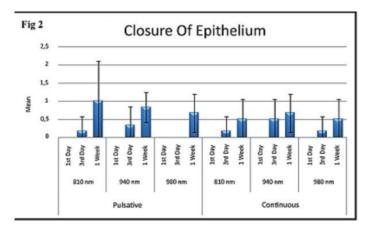

Figure 2. The mean degrees of closure of epithelium

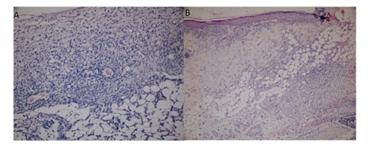

Figure 3. Granulation tissue on the 3rd day after surgery. A. 940 nm with chopped mode (x200). B. 810 nm in continuous mode (x100)

DISCUSSION

In dentistry, the used wave-lengths of the diode lasers are 655, 810, 940, 1064nm respectively (14). They are used for different clinical applications such as cutting/destructing tissues and coagulating bleeding. 810, 940 and 980nm wave-lengths are ideal for soft tissue applications due to the well absorption characteristics by melanin and hemoglobin with a penetration depth between 0.5 to 3 mm. Not only the wave-length but the power, pulse duration, fiber diameter, and frequency may also affect the cutting efficiency of lasers on the soft tissues. Thermal damage of the tissue may be influenced by the following factors: transmission, output power, wave-length, affinity with the

target tissue, and type of the optic fiber (14). Yammie et al. (14) investigated diode lasers with three different wavelengths 810, 940, 980nm similar to our study. They have created 10 incisions measuring 10 mm in length and 2 mm in depth on fourteen male rabbits' ventral surface of their tongues. The laser parameters were 2 W with continuous mode, delivered using a 400 nm optical fiber. They've detected similar thermal changes in different wave-length groups. They've reported that there was no statistically significant difference for the cutting depth and the incision's width. They've observed that 940nm group showed a wider marked thermal change zone but there was no statistically significant difference between the groups. The highest necrotic zone reported at 980 nm group but there was no statistically significant difference. either. They also reported no significant difference for inflammatory zones among the groups (14). Similar to Yammie et al's study, our results showed no statistically significant difference of the different wave-lengths for the inflammatory zones; we also found no statistically significant difference between chopped and continuous modes.

Jin et al. (15) investigated guinea pig mucosa wound healing on the 15 mm length incisions created by a scalpel, diode laser and Er,Cr:YSGG laser. The laser used in this research is 810nm diode laser with pulse length of 0.5 ms continuous wave, 2 W of power, and aiming beam of 635nm. They used continuous mode and with non-contact technique. The inflammatory response at diode laser group had the lowest values at post surgery of the first day but at postsurgical 3 and 5 day groups the inflammation at the diode laser group was the highest (15). They also investigated TNF- α and TNF- β 1 expression in the groups and concluded that diode laser was a well device for oral mucosal incisions but the tissue damage created by diode laser was higher than the scalpel or Er,Cr:YSGG laser. Kaur et al. (16) investigated two different techniques as scalpel and diode laser (810nm) for uncovering the implants, found no statistical significant difference between healing index scores. Saperia et al.'s research which was the first research to investigate the effect of laser on wound healing. They made whole layered wounds in pigs, and created three different group as irradiation with heliumneon laser, tungsten-light, and no-light each other. They suggested that laser irradiation increased collagen synthesis (17).

Suzuki et al (18) investigated the wound healing efficiency of the 660nm diode laser with different energy intensities in a rat incision wound model. Samples were divided into groups to receive 660nm diode laser irradiation at an energy intensity of 0 (control), 1, 5 or 10 J/cm2 twenty four hours after the operation. Tissue sections were stained with hematoxylin-eosin and to determine the number of macrophages around the wound. They found that the 660nm diode laser with an energy intensity of 1 and 5 J/cm2 increased wound healing in the rat incision,

Ann Med Res 2019;26(8):1647-54

while increasing laser irradiation could not provide this increase. Mun et al. (19) conducted an animal research to clarify the effect of diode laser on wound healing based on microscopic findings. The diode laser at wavelengths of 655, 785 and 850nm was applied to rat skin for 9 days, 20 minutes per day for rat skin. They concluded that the 850nm group resulted in the greatest amount of collagen formation, that the diode laser had positive effects on fibroblast and collagen formation and provided better wound healing. In our study, there was no statistically significant difference in the fibrosis between first, third, and seventh days for three wave-length when pulsed and continuous mode was used. This result may come from that the method difference. Saperia et al. (17), Suzuki et al. (18) and Mun et al. (19) did not create the wounds with laser, they just apply laser after the wound created to assess the healing properties. There are many studies assessing the healing effects of different kind of lasers on wounds/scars, but the studies assessing healing of wounds created by lasers are limited.

Bryant et al. (20) compared the incisional wound healing created by scalped and CO2 laser on canine oral mucosa and monitored at 3, 7, 14 days after the incision, they found a significant delay in the laser group and they linked the situation to excess thermal damage of the continuous wave laser beam. They also reported that short pulsedfree electron laser caused by the delay from the scalpel group on wound healing shortens. They concluded that the importance of laser pulse duration was much more important on the wound healing than the wavelength. Our study's results are compatible with Bryant et al's(20) findings, chopped mode laser applications, and showed faster epithelization than the continuous mode independent from the wave-length.

Havel et al. (21) compared 940nm and 1470nm wavelength laser diode system in vitro and in vivo. In vitro setup was in the pig and turkey tissue model and 20 patients with nasal obstruction due to hyperplasia of inferior nasal turbines for in vivo evaluation were included in the study. They reported that the healing process following diode laser application revealed to be improved using 1470nm diode laser compared to 940nm. In our study, 940nm and 810nm continuous mode applications show faster granulation tissue formation. Both Havel et al. (21) and our study's results may show that the higher wave-length laser applications may accelerate the healing process.

In conclusion, within the limitation of this study, the chopped mode of lasers accelerates the epithelization regardless of wave-lengths while 940nm and 810nm laser in continuous mode speeds up granulation and tissue formation.

Competing interests: The authors declare that they have no competing interest.

Financial Disclosure: There are no financial supports

Emre Aytugar ORCID: 0000-0002-0686-6476 Tugba Unver ORCID: 0000-0002-5208-0319 Tugce Bicer Aytugar ORCID: 0000-0003-4873-3038 Mert Celikten ORCID: 0000-0002-8215-3638 Firat Selvi {ORCID: 0000-0002-5133-8357 Fatma Canan Alatli ORCID: 0000-0002-9843-1284 Aslihan Usumez ORCID: 0000-0002-7222-7322

REFERENCES

- 1. Singer AJ, Mach C, Thode HC Jr, et al. Patient priorities with traumatic lacerations. Am J Emerg Med 2000;18:683-6.
- Bock O, Schmid-Ott G, Malewski P, et al. Quality of life of patients with keloid and hypertrophic scarring. Arch Dermatol Res 2006;297:433-8.
- 3. Gunay A, Atilgan S, Yesilova Y, et al. A comparative evaluation of the effects of bevacizumab and 5-fluorouracil on wound healing in rat model. Health Med 2012;6:3937-45.
- D'Arcangelo C, Di Nardo Di Maio F, Prosperi GD, et al. A preliminary study of healing of diode laser versus scalpel incisions in rat oral tissue: a comparison of clinical, histological, and immunohistochemical results. Oral Surg Oral Med Oral Pathol Oral Radiol Endod 2007;103:764-73.
- 5. Amaral MB, de Avila JM, Abreu MH, et al. Diode laser surgery versus scalpel surgery in the treatment of fibrous hyperplasia: a randomized clinical trial. Int J Oral Maxillofac Surg 2015;44:1383-9.
- Figurova M, Ledecky V, Karasova M, et al. Histological assessment of a combined low-level laser/light-emitting diode therapy (685 nm/470 nm) for sutured skin incisions in a porcine model: a short report. Photomed Laser Surg 2016;34:53-5.
- 7. Bhatsange A, Meshram EP, Waghamare A, et al. A clinical and histological comparison of mucosal incisions produced by scalpel, electrocautery, and diode laser: A pilot study. Journal of Dental Lasers 2016;10:37-42.
- Goharkhay K, Moritz A, Wilder-Smith P, et al. Effects on oral soft tissue produced by a diode laser in vitro. Lasers Surg Med 1999;25:401-6.
- AzevedoAS, Monteiro LS, Ferreira F, et al. In vitro histological evaluation of the surgical margins made by different laser wavelengths in tongue tissues. J Cliniexp Dent 2016;8:388-96.
- 10. Fornaini C, Merigo E, Sozzi M, et al. Four different diode lasers comparison on soft tissues surgery: a preliminary ex vivo study. Laser Ther 2016;25:105-14.
- 11. Angiero F, Benedicenti S, Romanos GE, et al. Treatment of hemangioma of the head and neck with diode laser and forced dehydration with induced photocoagulation. Photomed Laser Surg 2008;26:113-8.
- Laçin N, Kaya B, Deveci E, et al. Comparative Evaluation of Ozone Treatment in Critical Size Bone Defects Reconstructed with Alloplastic Bone Grafts. International J Clin Med 2018;9:566-79.
- 13. David CM, Gupta P. Lasers in dentistry: a review. Int Advanced Health Sci 2015;2:7-13.
- 14. Yammine S, Jabbour E, El Toum S, et al. Histological study of induced incisions on rabbits' tongues with three diode lasers with different wavelengths in continuous mode. Scientifica (Cairo) 2018;2018:2691942.
- 15. Jin JY, Lee SH, Yoon HJ. A comparative study of wound healing following incision with a scalpel, diode laser or Er,Cr:YSGG laser in guinea pig oral mucosa: A histological and immunohistochemical analysis. Acta Odontol Scand 2010;68:232-8.
- 16. Kaur M, Sharma YPD, Singh P, et al. Comparative evaluation

Ethical approval: Ethical clearance was taken from Committee on Animal Research of Bezmialem Vakif University (Protocol number: 2015/243).

of efficacy and soft tissue wound healing using diode laser (810 nm) versus conventional scalpel technique for second-stage implant surgery. J Indian Soc Periodontol 2018;22:228-34.

- 17. Saperia D, Glassberg E, Lyons RF, et al. Demonstration of elevated type I and type III procollagen mRNA levels in cutaneous wounds treated with helium-neon laser. Proposed mechanism for enhanced wound healing. Biochem Biophys Res Commun 1986;138:1123-8.
- Suzuki R, Takakuda K. Wound healing efficacy of a 660-nm diode laser in a rat incisional wound model. Lasers Med Sci 2016;31:1683-9.
- 19. Mun S, Cheon M, Kim SH, et al. The effect of laser diode irradiation on wound healing of rat skin. J Cosmet Laser Ther 2013;15:318-25.
- Bryant GL, Davidson JM, Ossoff RH, et al. Histologic study of oral mucosa wound healing: a comparison of a 6.0- to 6.8-micrometer pulsed laser and a carbon dioxide laser. Laryngoscope 1998;108:13-7.
- 21. Havel M, Betz CS, Leunig A, et al. Diode laser-induced tissue effects: in vitro tissue model study and in vivo evaluation of wound healing following non-contact application. Lasers Surg Med 2014;46:449-55.