# Slient death

#### Bilgehan Demir

Malatya Training and Research Hospital Clinic of Emegency Medicine, Malatya, Turkey Copyright © 2019 by authors and Annals of Medical Research Publishing Inc.

#### Dear Editor,

Occipital condyle fractures are often a rare craniocervical injuries occurring at high speeds (1). Conservative treatment is enough. X-rays may not be seen, but can be diagnosed by computed tomography. Treatment is usually conservative but surgery may only be required in the presence of atlantooccipital dislocation. Causes neurological disorders such as lower cranial nerve defects or extremity weakness. BT was not common in past periods. Therefore, data on this rare fracture is very small. Mueller et al. have reported OCF incidence as 1.19%/5 years in their study they have performed recently (2). Mortality risk is high in undiagnosed cases. For the prevention of this situation, In all symptomatic or asymptomatic highspeed head trauma cases, when clinical examination is required with CT.

In this letter, we present an occipital condyle fracture detected during the diagnosis and treatment of the patient, who was brought to our emergency department due to a car accident and did not have any active complaints other than neck pain, and emphasized the importance of this fracture.

Evaluation of vital parameters in the emergency room of the patient was normal. On physical examination of the patient, there were abreze areas on the anterior chest wall and a few parts of the face due to trauma. In radiological imaging of patient, on thorax tomography, left lung parenchyma revealed diffuse contusion, but no rib fracture. On the other hand, left occipital condylar fracture (figure 1) is determined in brain tomography. Since the patient has a condylar fracture, brain and cervical magnetic resonance imaging was performed on the patient in order to determine whether there is any connective tissue damage. No damage was determined in soft tissue. In the evaluation of the patient by the neurosurgery clinic, it was suggested that surgery for the condyle fracture was not necessary and the patient should use a cervical collar for 12 weeks.

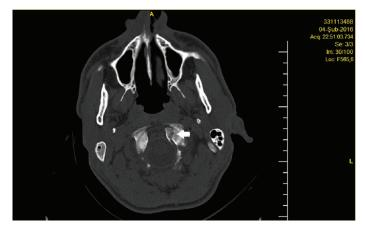

**Figure 1.** Non -deplace left occipital condyle fracture is observed on axial section of cranial CT

First description of OKK has been performed by BELL on 1817 (3). In literature, OKK cases have been described in fatal accidents with atlanto-occipital dislocation or fracture due to severe head trauma.(4-5). Generally, damage in twelfth (12th) cranial nerve is observed in these fractures, and damage in ninth, tenth and eleventh cranial nerves can also be observed due to their proximity. Damage in all of those four nerves (9th through 12th cranial nerves) can also be observed and this condition is named as COLLET-SICARD syndrome (6). Fatal cases can be observed in more advanced forms, atlantooccipital dislocations.

The recognition of soft tissue injuries is important in patients with blunt head trauma. In these patients, CT findings including craniocervical junction require more investigation including a detailed neurological examination and MRI imaging. Clinical examination and conservative treatment may save the lives of these patients.

This case has been issued as a poster in 12th National Emergency Medicine Congress organized by Emergency Medicine Physicians Association of Turkey (ATUDER).

Received: 07.12.2018 Accepted: 04.02.2019 Available online: 07.02.2019
Corresponding Author: Bilgehan Demir, Malatya Training and Research Hospital Clinic of Emegency Medicine, Malatya, Turkey E-mail: bilgehandemir44@gmail.com

## Ann Med Res 2019;26(5):964-5

Financial Disclosure: There are no financial supports

Bilgehan Demir ORCID: 0000-0003-3458-2398

### **REFERENCES**

- Tintinali J, Stephan J, John O, David C e.d., Specific Spinal Injuries, tintinali 2013:1711.1
- Mueller FJ, Fuechtmeier B, Kinner B, et al. Occipital condyle fractures. Prospective follow-up of 31 cases within 5 years at a level 1 trauma centre. Eur Spine J 2012;21:289-94.
- 3. Bell C. Surgical observations. Middlesex Hosp J 1817;4:469-70
- 4. Bucholz RW, Burkhead WZ. The pathological anatomy of fatal atlanto-occipital dislocations. J Bone Joint Surg Am 1979;61:248-50.
- 5. Jones DN, Knox AM, Sage MR. Traumatic avulsion fracture of the occipital condyles and clivus with associated unilateral atlanto-occipital distraction. AJNR Am J Neuroradiol 1990;11:1181-3.
- 6. Bridgam SA, McNab W. Traumatic occipital condyle fracture, multiple cranial nerve palsies, and torticollis: a case report and review of the literature. Surg Neurol 1992;38:152-6.