# The investigation of vasospastic effect of hemostatic matrix used in intracranial operations on cerebral arteries

Goktug Akyoldas<sup>1</sup>, Orhan Kalemci<sup>2</sup>, Ayca Ersen Danyeli<sup>3</sup>, Onur Acıs<sup>1</sup>, Ceren Kizmazoglu<sup>2</sup>,Koray Ur<sup>4</sup>, Mehmet Nuri Arda<sup>2</sup>

<sup>1</sup>Koc University, Faculty of Medicine, Department of Neurosurgery, Istanbul, Turkey <sup>2</sup>Dokuz Eylul University Hospital, Department of Neurosurgery, Izmir, Turkey <sup>3</sup>Dokuz Eylul University Hospital, Department of Pathology, Izmir, Turkey <sup>4</sup>Cigli Education and Research Hospital, Department of Neurosurgery, Izmir, Turkey

Copyright © 2019 by authors and Annals of Medical Research Publishing Inc.

#### Abstract

**Aim:** We aimed to investigate the vasospastic effect of thrombin-based hemostatic matrix on the basilar arteries in rats. **Material and Methods:** A total of 28 female albino Wistar rats were used in the study. The rats were randomly assigned to four groups. The rats in group I (control group) were sacrificed without surgical manipulation. We injected 0.1 mL of nonheparinized autologous arterial blood into the cisterna magna of the rats in group II, 0.1 mL of hemostatic matrix into the cisterna magna of the rats in group III, and 0.1 mL of a mixture of nonheparinized autologous arterial blood and the hemostatic matrix into the cisterna magna of the rats in group IV. The experimental rats were sacrificed 48 hours after injections. Three sections were obtained from each rat's basilar arteries and photographed under a light microscope. Basilar artery cross-section areas were measured using computerized image analysis systems.

**Results:** Mean basilar artery cross-sections of all groups revealed statistically a significant difference between only group I and group II. The mean basilar artery cross-sec-tion areas of groups II, III, and IV decreased by 36%, 19%, and 22%, respectively, in comparison with those of group I.

**Conclusion:** Although our results pertaining to thrombin-based hemostatic matrix were not statistically significant, it is hypothesized that this matrix has a vasospastic effect on arteries. Therefore, it important to remember that when such a matrix is used in cranial surgery, the thrombin contained therein could have a vasospastic effect on cerebral arteries.

Keywords: Cerebral vasospasm; hemostatic matrix; thrombin; rat; subarachnoid hemorrhage.

### INTRODUCTION

Cerebral vasospasm (CVS) is an extended and reversible arterial constriction that develops after subarachnoid hemorrhage (SAH), traumatic brain damage, intraventricular hemorrhages, meningeal infections, and craniotomy procedures (1-4). Mortality and morbidity attributed to CVS are often caused by decreased perfusion of affected arteries (5). Although the pathogenesis of CVS is still controversial, it is thought to be linked to extravasated platelet and erythrocyte lysis products, along with inflammatory mediators, in the subarachnoid space (6).

Thrombin (activated coagulation factor II) is a protein

that has many effects in the coagulation cascade. A large amount of thrombin is produced during SAH. In addition, the well-known potent spasmogenic affecteffect of thrombin causes CVS (7). In current surgical practice, thrombin-based hemostatic matrix agents are widely used for the purpose of hemostasis. In particular, they are used not only in neurosurgery (8) but also in urologic (9), cardiothoracic (10), endoscopic (11), and gynecological procedures (12). When used in neurosurgery, hemostatic matrix agents may cause cerebral arterial CVS because of their high thrombin content,. There is a gap in literature regarding the effects of hemostatic matrix agents on CVS after intracranial surgery. In this study, we aimed to investigate the vasospastic effect of thrombin-containing hemostatic matrix on the basilar arteries in rats.

**Corresponding Author.** Goktug Akyoldas, Koc University, Faculty of Medicine, Department of Neurosurgery, Istanbul, Turkey **E-mail:** goktug\_akyoldas@hotmail.com

Received: 24.05.2019 Accepted: 07.08.2019 Available online: 09.08.2019

## **MATERIAL and METHODS**

The experiment was performed in accordance with institutional guidelines for the care and use of laboratory animals, and our University Hospital Animal Research Ethics Committee approved all protocols.

In total, 28 adult male albino Wistar rats, weighting 250-300 g, were used the study. To determine groups and numbers, we followed the guidelines of the "Experimental Design" page at the website of the National Center for the Replacement, Refinement & Reduction of Animals in Research (http://www.nc3rs.org.uk/experimentaldesign).

#### **Animal groups**

Rats were randomly assigned to four groups. Those in group I (control; n=7) underwent no procedure; those in group II (SAH group; n=7) received only SAH-inducing material; those in group III (hemostatic matrix group; n=7) received only thrombin-based hemostatic matrix; and those in group IV (SAH + hemostatic matrix group; n=7) received an equal mixture of SAH-inducing material and hemostatic matrix. All animals were kept at the same environmental temperature (22 °C) and humidity. Throughout the experiment, the rats were allowed free access to food and water.

#### Experimental model of subarachnoid hemorrhage

The rats were initially anesthetized with intraperitoneal injections of ketamine hydrochloride (60 mg/kg) and xylazine (10 mg/kg); spontaneous respiration continued throughout the procedures. In addition, all rats were injected with 50 mg/kg cefazolin sodium for preoperative antibiotic prophylaxis.

Experimental SAH was induced according to a modified model of single injection in rats (13). Under sterile conditions, a linear incision was made, the posterior cervical muscles were dissected, and the atlantooccipital membrane was exposed. Under microscopic view, the atlantooccipital membrane was opened and the dura mater was located (Figure 1). A needle was inserted into the cisterna magna, and 0.1 mL of cerebrospinal fluid was withdrawn. For rats in group II, the same amount of fresh nonheparinized autologous blood obtained from the tail artery was injected into subarachnoid space. For rats in group III, the same amount of thrombin-based hemostatic matrix (FLOSEAL; Baxter Healthcare Corporation, Deerfield, Ill.) was injected into the subarachnoid space. For rats in group IV, a mixture of equal amounts (0.1 mL) of the fresh nonheparinized autologous blood obtained from the tail artery and thrombin-based hemostatic matrix was injected into subarachnoid space to simulate a real operative site. The rats were euthanized 48 hours after the injections and were transcardially perfused first with 50 mL of phosphate-buffered saline and then with 100 mL of 4% paraformaldehyde to fix the basilar arteries at their in situ diameters.

#### Histopathologic examination

All tissue specimens were kept for 10 days in containers that contained 10% formaldehyde solution. The tissue specimens were embedded in paraffin blocks and cut into 0.5-µm sections. Then the specimens were stained with hematoxylin and eosin. Three sections were taken from the proximal, middle, and distal portions of all basilar arteries. The basilar artery sections were evaluated and digitally photographed by an examiner (unaware of experimental condition) under a light microscope (Eclipse Cli; Nikon, Minato, Tokyo). A cross-sectional area (CSA) of each basilar artery was measured with NIS Elements 04.00 (Nikon) software. Means of all three sections' measurements were calculated for all specimens.

#### Statistical evaluation

One-way analysis of variance was performed to compare the mean basilar artery CSAs of the groups. For dual comparison of mean basilar artery CSAs the groups, Tukey's honest significant difference test was used. A p level of less than 0.05 was accepted as level of significance. Statistical Analysis and Service Solutions (SPSS) version 22.0 was used for statistical analysis.

## RESULTS

Macroscopic inspection of the harvested brains from groups II and IV revealed diffuse SAH in the basal cisterns, confirming the adequate subarachnoid distribution of blood from the cisterna magna injection site (Figure 1).

Figure 2 is the microscopic view of each group's basilar artery cross-sections stained with hematoxylin and eosin. One-way analysis of variance for comparing the mean basilar artery CSAs of the groups yielded statistically significant results (p = 0.014). Table 1 shows mean values and rates of decrease in basilar artery CSAs. The mean basilar artery CSAs for group I and group II were 10.980.86  $\mu$ m<sup>2</sup> and 7014.43  $\mu$ m<sup>2</sup>, respectively. The difference between these two groups was statistically significant (p=0.008). The mean basilar artery CSA in group II was 36% smaller that of group I.

The mean basilar artery CSA for group III was 8868.29 um<sup>2</sup>, which was 19% smaller than that of group I; however, the difference between these CSAs was not statistically significant (p=0.252). Table 2 shows the results of Tukey's honest significant difference test. The mean basilar artery CSA for group IV) was 8568.86 µm<sup>2</sup>, which was 22% smaller than that of group I; however, the difference between these two groups was statistically insignificant (p=0.158). The difference between the mean basilar artery CSAs for groups II (7014.43 µm<sup>2</sup>) and IV (8568.86 µm<sup>2</sup>) was statistically insignificant (p=0.509). The difference between the mean basilar artery CSAs for groups III (8868.29 µm<sup>2</sup>) and IV (8568.86 µm<sup>2</sup>) was statistically insignificant (p=0.993). The difference between the mean basilar artery CSAs for groups III (8868.29 µm<sup>2</sup>) and II (7014.43 µm<sup>2</sup>) was statistically insignificant (p=0.359).

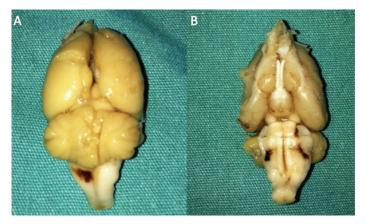

Figure 1. Blood clots in the subarachnoid space (A) Ventral surface of the rat brain. (B) Dorsal surface of the rat brain

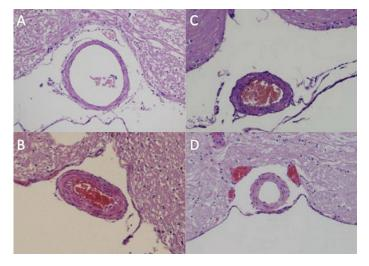

**Figure 2.** Microscopic views of each group basilar artery crosssections stained with Hematoxylin & Eosin. (A) Group 1: Control group. (B) Group 2: having only SAH. (C) Group 3: Only thrombinbased hemostatic matrix administered group. (D) Group 4: Equal mixture of the SAH + Hemostatic matrix administered group

Table 1. Basilar artery Cross-Sectional Area Measurements (µm²). (SAH; subarachnoid hemorrhage SD; standard deviation)					
Groups	Mean±SD (µm²)	Decrease (frequency; %)	Minimum	Maximum	
Control	10980.86±1764	_	8631	13563	
SAH	7014.43±1404	36	5252	9238	
FloSeal®	8868.29±1057	19	6581	11325	
FloSeal® + SAH	8568.86±2999	22	2685	11416	
SAH; subarachnoid hemorrhage SD; standard deviation					

Table 2. Tukey HSD Test Analysis Results				
Compariso	Significance			
	Group 2	.008		
Group 1	Group 3	.252		
	Group 4	.158		
	Group 1	.008		
Group 2	Group 3	.359		
	Group 4	.509		
	Group 1	.252		
Group 3	Group 2	.359		
	Group 4	.993		
	Group 1	.158		
Group 4	Group 2	.509		
	Group 3	.993		

## DISCUSSION

The thrombin-based hemostatic matrix is commonly used for various surgical interventions. The risk of CVS must be taken into account, especially in cranial surgery. This study demonstrated that thrombin-based hemostatic matrix causes a statistically insignificant degree of CVS.

CVS is defined as a reversible, self-limited narrowing of the intracranial arteries several days after a subarachnoid hemorrhage. In addition, CVS may occur after traumatic brain damage, intraventricular hemorrhages, meningeal infections, and craniotomy procedures (1-4) It is associated with clinical worsening as a result of delayed cerebral ischemia and can affect up to 40% of patients with subarachnoid hemorrhage (14-16). In addition, CVS may occur without angiographically confirmed narrowing (16).

CVS is hypothesized to be caused by spasmogenic agents that arise from subarachnoid blood degradation (17). This hypothesis is supported by findings in the literature of clot removal and cisternal irrigation (18). Active thrombin is normally present in immeasurable amounts in cerebrospinal fluid. It reaches very high levels after SAH, and the level is strongly correlated with the severity of vasospasm (19); thus thrombin is regarded as a potent spasmogenic enzyme (7). A recent study of the effect of thrombin on cerebral arteries in rats with experimental SAH revealed that thrombin is an independent factor in the development of CVS (20).

Thrombin-based FLOSEAL Hemostatic Matrix is a newgeneration topical hemostatic agent that is obtained by combining a high dose (2500 IU) of human thrombin and gelatinized bovine collagen. It has proved effective in stopping bleeding and shortening operation duration, thereby lessening damage to surrounding neural tissue in cranial and spinal operations (21-23)

Large numbers of rats can be used in studies, are easy to handle, and are inexpensive (24). Considering these rationales, we used rats in this study. With regard to endovascular vessel perforation and experimental models of SAH involving single and double injection into the cisterna magna, the mortality rate is lower in the singleinjection model (0%) than in the double-injection model (9%) or in endovascular perforation (56.7%) in studies previously performed on rats (25). In our study, in which the single-injection method was used, the mortality rate was 0%. In other studies, vasospasm was most severe 48 hours after development of experimental SAH in rats (24). Therefore, the rats were sacrificed 48 hours after the induction of SAH, at the time of maximal vasospasm. It was showed that the most appropriate clinically correlated method of quantifying vasospasm on rats is basilar artery CSA measurement. In view of the aforementioned literature, we evaluated the severity of CVS by measuring basilar artery CSA.

The statistically significant difference between the mean basilar artery CSAs in group I and group II (36%; p=0.008)

verifies the validity of our experimental SAH model. The 19% difference between the mean basilar artery CSAs in groups I and III was not statistically significant; the reason for the decrease might be explained by the vasospastic effect of thrombin. The amount of thrombin in CSF after SAH was reported to be closely related to the incidence and severity of vasospasm (26,27). The difference between the mean basilar artery CSAs of groups II and III was also statistically insignificant. However, the difference between the mean basilar artery CSAs of groups I and III was 19%, which indicates that vasospasm is a process that does not depend solely on thrombin; inflammatory mediators and blood lysis products also play a role. Likewise, the difference between the mean basilar artery CSAs of groups III and IV was statistically insignificant, but the difference between basilar artery CSAs of groups I and IV was 22%. This result demonstrates that the vasospastic effect is stronger under conditions that best resemble the operative site, in which thrombin-based hemostatic matrix is present with blood, in comparison with thrombin-based hemostatic matrix injection alone.

Limitations of this study include a small sample size and the use of animals rather than human subjects. Clinical trials and long-term animal studies with higher numbers of "subjects" would distinguish the indications and contraindications of hemostatic agents more precisely manner and demonstrate side effects more clearly.

## CONCLUSION

Although the results pertaining to thrombin-based hemostatic matrix were not statistically significant, the matrix does have a vasospastic effect on rat basilar arteries. It is therefore important to remember that when this matrix is used in cranial surgery, the thrombin contained therein could have a vasospastic effect on cerebral arteries.

Acknowledgement

English language editing of this article was partly supported by Turkish Neurosurgical Society.

Competing interests: The authors declare that they have no competing interest.

Financial Disclosure: There are no financial supports Ethical approval: Dokuz Eylul University Faculty of Medicine Experimental Animals Local Ethics Committee No: 70/2013

Goktug Akyoldas ORCID: 0000-0003-4234-6520 Orhan Kalemci ORCID: 0000-0002-8607-6860 Ayca Ersen Danyeli ORCID: 0000-0001-8015-9916 Onur Acıs ORCID: 0000-0003-2509-9361 Ceren Kizmazoglu ORCID: 0000-0001-6146-0842 Koray Ur ORCID: 0000-0002-2755-5992 Mehmet Nuri Arda ORCID: 0000-0003-4934-8908

## REFERENCES

- 1. Takayama M, Kashiwagi M, Hara K, et al. Basal subarachnoid hemorrhage by rupture of arteriovenous malformation at the cerebellopontine angle. Neuropathology 2017;37:441-44.
- 2. deSouza RM, Shah M, Koumellis P, et al. Subarachnoid haemorrhage secondary to traumatic intracranial aneurysm of the posterior cerebral circulation: case series and literature review. Acta Neurochir (Wien) 2016;158:1731-40.

- 3. Tan D, Daly C, Xenos C, et al. Glioblastoma presenting as spontaneous subarachnoid hemorrhage: a technical case note of combined endovascular and microsurgical vision sparing treatment. World Neurosurg 2019;128:426-30.
- Chaichana K, Riley LH 3rd, Tamargo RJ. Delayed cerebral vasospasm secondary to bacterial meningitis after lumbosacral spinal surgery: case report. Neurosurgery 2007;60:E206-01.
- 5. Lee J, Sagher O, Keep R, et al. Comparison of Experimental Rat Models of Early Brain Injury after Subarachnoid Hemorrhage. Neurosurgery 2009;65:331-43.
- 6. Weir BKA, Macdonald RL, Stoodley M. Etiology of cerebral vasospasm. Acta Neurochir (Wien) 1999;72:27-46.
- Hirano K, Hirano M. Current Perspective on the Role of the Thrombin Receptor in Cerebral Vasospasm After Subarachnoid Hemorrhage. J Pharmacol Sci 2010;114:127-33.
- 8. Fiss I, Danne M, Stendel R. Use of gelantin-thrombin matrix hemostatic sealant in cranial neurosurgery. Neurol Med Surg 2007;47:462-7.
- 9. Breda A, Stepanian SV, Lam JS, et al. Use of haemostatic agents and glues during laparoscopic partial nephrectomy: a multi-institutional survey from the United States and Europe of 1347 cases. Eur Urol 2007;52:798-803
- 10. Oz MC, Cosgrove DM 3rd, Badduke BR, et al. Controlled clinical trial of a novel hemostatic agent in cardiac surgery. Ann Thorac Surg 2000;69(5):1376-82.
- 11. Cappabianca P, Esposito F, Esposito I, et al. Use of a thrombingelatin haemostatic matrix in endoscopic endonasal extended approaches: technical note. Acta Neurochir (Wien) 2009;151:69-77.
- 12. Muzii L, Perniola G, Plotti F. A new technique for laparoscopic stripping of endometrioma: FloSeal hemostatic agent for hemostasis of the ovarian wall. J Minim Invasive Gynecol 2007;14:S130.
- 13. Solomon RA, Antunes JL, Chen RY, et al. Decrease in cerebral blood flow in rats after experimental subarachnoid hemorrhage: a new animal model. Stroke 1985;16:58-6.
- 14. Durrant JC, Hinson HE. Rescue therapy for refractory vasospasm after subarachnoid hemorrhage. Curr Neurol Neurosci Rep 2015;15:521.
- 15. Bauer AM, Rasmussen PA. Treatment of intracranial vasospasm following subarachnoid hemorrhage. Front Neurol 2014;5:72.
- 16. Francoeur CL, Mayer SA. Management of delayed cerebral ischemia after subarachnoid hemorrhage. Crit Care 2016;20:277.
- 17. Li K, Barras CD, Chandra RV, et al. A review on the management of cerebral vasospasm following aneurysmal subarachnoid haemorrhage. World Neurosurg 2019;126:513-27.
- Kim JH, Yi HJ, Ko Y, et al. Effectiveness of papaverine cisternal irrigation for cerebral vasospasm after aneurysmal subarachnoid hemorrhage and measurement of biomarkers. Neurol Sci 2014;35:715-22.
- 19. Prunell GF, Svendgaard N, Alkass K, et al. Inflammation in the Brain After Experimental Subarachnoid Hemorrhage. Neurosurgery 2005;56:1082-92.
- Li G, Wang Q, Lin T, et al. Effect of thrombin injection on cerebral vascular in rats with subarachnoid hemorrhage. J Int Med Res 2019;14:2819-31.
- 21. Gazzeri R, Galarza M, Neroni M, et al. Minimal craniotomy and matrix hemostatic sealant for the treatment of spontaneous supratentorial intracerebral hemorrhage. J Neurosurg 2009;110:939-42.
- 22. Renkens KL Jr, Payner TD, Leipzig TJ, et al. A multicenter,

prospective, randomized trial evaluating a new hemostatic agent for spinal surgery. Spine (Phila Pa 1976) 2001;26:1645-50.

- 23. Luh HT, Huang AP, Yang SH, et al .Local hemostatic matrix for endoscope-assisted removal of intracerebral hemorrhage is safe and effective. J Formos Med Assoc 2018;117:63-70.
- 24. Delgado T, Brismar J, Svendgaard NA. Subarachnoid haemorrhage in the rat: Angiography and fluorescence microscopy of the major cerebral arteries. Stroke 1985;16,595-602.
- 25. Gules I, Satoh M, Clower BR, et al. Comparison of three rat models of cerebral vasospasm. Am J Physiol Heart Circ Physiol 2002;283:H2551-9.
- 26. Kasuya H, Shimizu T, Takakura K. Thrombin activity in CSF after SAH is correlated with the degree of SAH, the persistence of subarachnoid clot and the development of vasospasm. Acta Neurochir (Wien) 1998;140:579-84.
- 27. Suzuki M, Kudo A, Otawara Y, et al. Extrinsic pathway of blood coagulation and thrombin in the cerebrospinal fluid after subarachnoid hemorrhage. Neurosurgery 1999;44:487-93.